

FIG. 1

COMBI-POLAR SENSING OF
A NORMAL SINUS RHYTHM

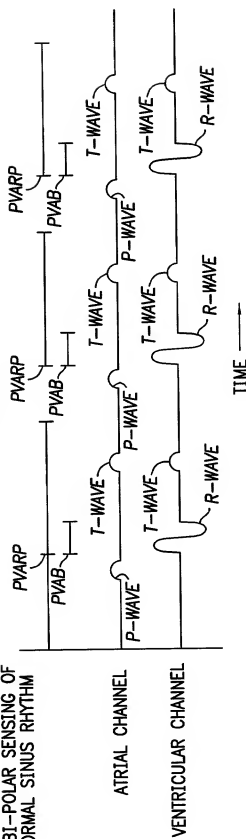

FIG. 2

COMBI-POLAR SENSING OF
AN ATRIAL TACHYRHYTHMIA

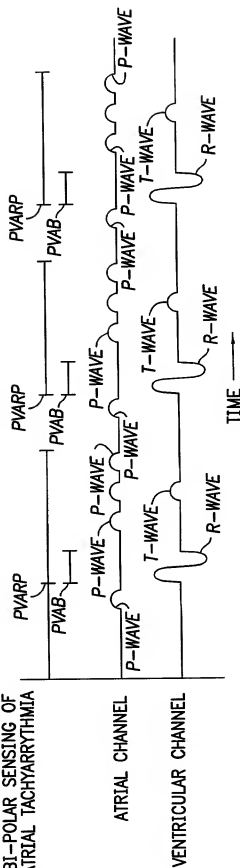

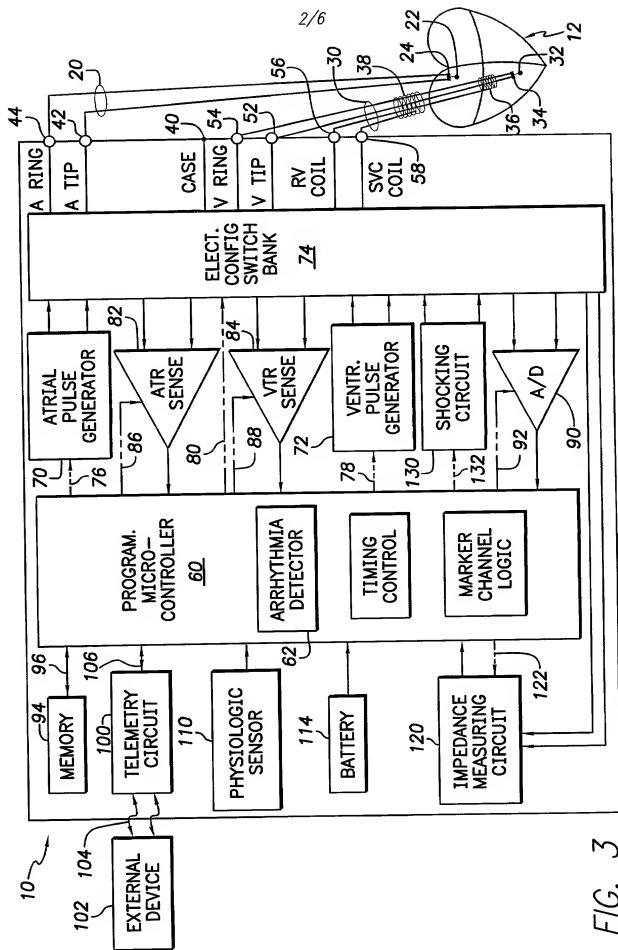

FIG. 3

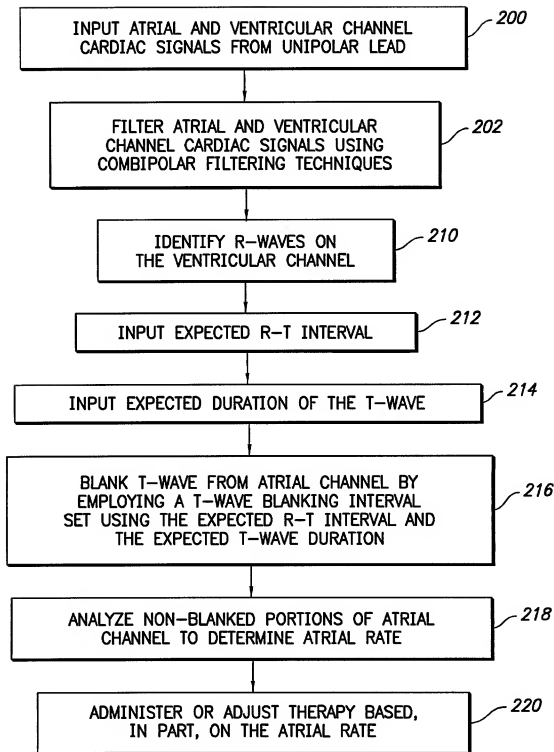

FIG. 4

COMBI-POLAR SENSING USING
T-WAVE BLANKING INTERVAL



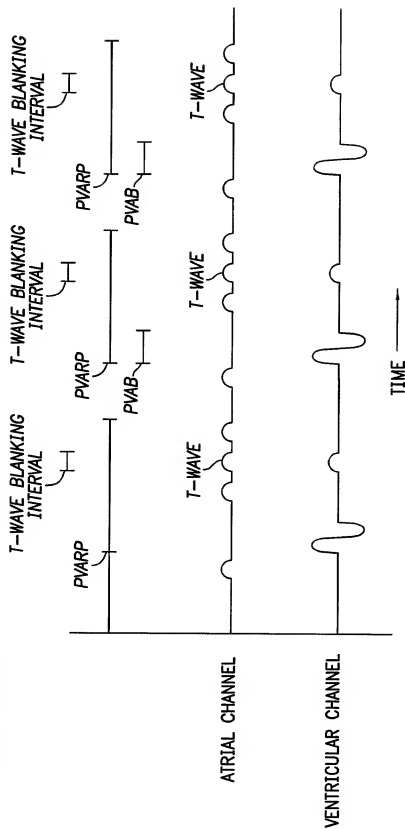

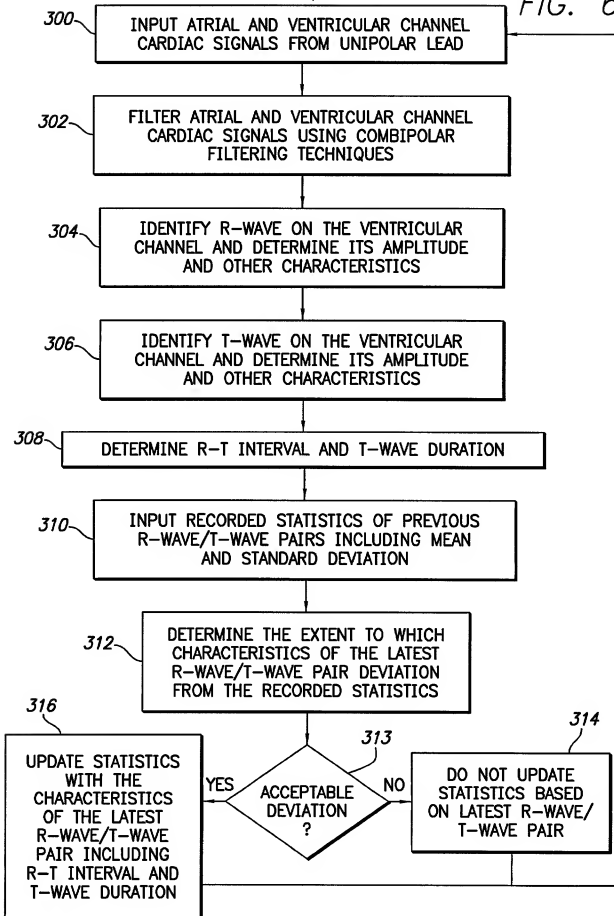

FIG. 7



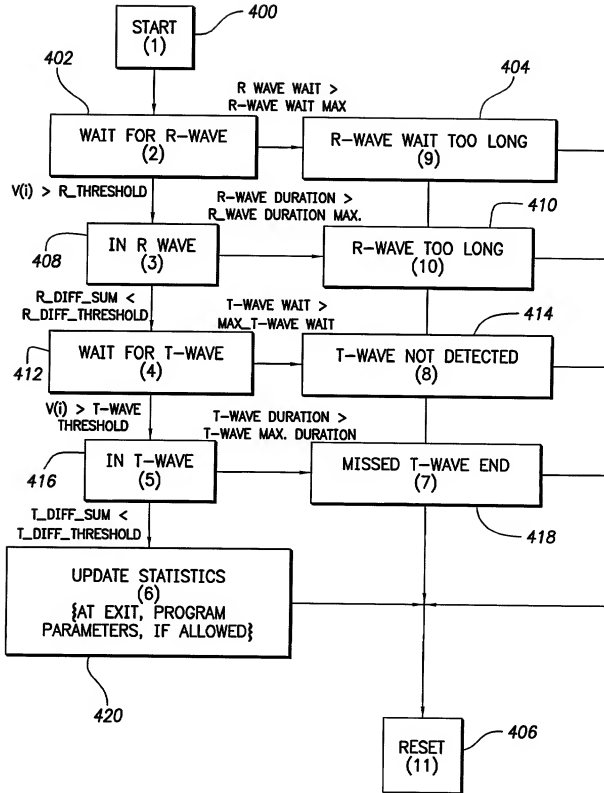

1003224 102501